Experience with Titanium Elastic Nails (TENS) for Femur Fracture and its Complications among 5-15 Years Age Group in Odisha: A Prospective Study

**Orthopaedics Section** 

MANORANJAN MALLIK<sup>1</sup>, T. SURESH KUMAR GUPTA<sup>2</sup>, RAMESH CHANDRA MAHARAJ<sup>3</sup>, DILLIP KUMAR CHAND<sup>4</sup>, PRAMOD KUMAR SAHOO<sup>5</sup>, DEBI PRASAD NANDA<sup>6</sup>

CC) BY-NC-ND

# ABSTRACT

**Introduction:** Paediatric femur fracture management is still a controversial issue, because of the natural healing power of this age group. One school of thought endorses conservative management i.e., hip spica cast and other group of orthopaedic surgeons with advent of newer surgical techniques prefer surgical management of this fracture.

**Aim:** To analyse the results of paediatric femur fracture treated with Titanium Elastic Nails (TENS) among 5-15 years age group in Odisha.

**Materials and Methods:** This was a prospective observational study of 25 cases of paediatric femur fracture treated with TENS in Department of Orthopaedic, Sriram Chandra Bhanja Medical College and Hospital (SCBMCH), from July 2017 to December

2019 and functional results were analysed with Flynn TEN scoring criteria. Radiological assessment was done by Anthony scale for grading of callus formation.

**Results:** Excellent results were achieved in 19 (76%), satisfactory in 4 (16%) and poor in 2(8%) cases as per Flynn criteria. Average time for full weight bearing was after the fracture union which was evident in radiology with a mean of 7.9 weeks (range 6-12 weeks). The common complications were pain around knee 6(24%), limb length discrepancy 6(24%) followed by bursa at tip of nail in 5 (20%) that subsided after nail removal.

**Conclusion:** TENS is an effective modality of surgical method for paediatric femoral shaft fracture with precise technique and proper after care.

Keywords: Flynn criteria, Functional outcome, Paediatric femur fracture

## **INTRODUCTION**

Till today paediatric femur fracture management is a controversial issue. Until recently application of traction followed by cast application was the preferred method of treatment of diaphysial femur fracture in children [1,2]. This method stood the test of time as it was relatively easy with rare permanent complications like limb length discrepancy or malunion due to the amazing healing power of this age [3].

However, with advent of newer technique, orthopaedic surgeons have tried variety of other methods to avoid prolonged immobilisation specially in polytrauma children [4,5]. Recent study has also shown the increased awareness of the psychosocial and the economic effect of spica cast immobilisation on children and their families [6]. Operative management offers huge advantage to child and family, by short hospitalisations, free movement without cast, better hygiene and shorter school absence.

External fixation has yielded good results with complications like short term loss of knee motion and pin tract infection are common but easy to treat [7]. Osteosynthesis with plate is another option, but seems a bit more aggressive for paediatric femur fracture in terms of blood loss, soft tissue injury where other less invasive options are available [8]. Ante grade IM nailing is better than cast for adolescents but not in paediatric age group with possible complications like avascular necrosis of head of femur, trochanteric growth arrest and coxa vara [9,10].

Hence, ideal implant for the paediatric femur fracture would be a simple, intramedullary nail maintaining alignment of fracture and allowing early mobilisation until bridging callus formation [11]. And all these features are available with titanium elastic nail which is simple, flexible, available in all sizes and elastic enough to insert easily, used in retrograde manner without injuring the growth plate around hip or knee [12].

Many studies [13,14] are available with excellent to good results for paediatric femur fracture fixed with TENS but usually associated with complications like entry site irritation, limb length discrepancy, malalignment. Only one study has been conducted in Eastern India like Odisha where this institution exists [15]. Hence, the present study is an attempt to analyse the results as well as the complications of paediatric femur fracture fixed with TENS to find out its efficacy in our population.

# MATERIALS AND METHODS

This was a prospective observational study conducted in Department of Orthopaedics, Sriram Chandra Bhanja Medical College and Hospital after ethical committee approval (No. 971) from July 2017 to December 2019. Twenty five cases (n=z2pq/d2, z-confidence coefficient =1.96, p-proportion of outcome 0.5, q(1-p)=0.5, d-absolute precision 0.2, n=24) of paediatric femur fracture fixed with TENS under fluoroscopic control were included. An informed consent was obtained from all patients. Patients with closed shaft of femur fracture between age group 5-15 years were included in the study. Open fractures, fractures involving the epiphyseal ends and fracture associated with neurovascular injury were excluded from the study. The surgery was performed within 3-5 days of injury. The duration of the surgery was 30-45 minutes.

Patients were hospitalised for an average of one week.

All patients were evaluated with complete blood count, anteroposterior and lateral view of the affected limb, the normal limb and followed-up with standard preoperative protocol. All were posted for surgery under caudal or general anaesthesia after obtaining preoperative fitness and consent for surgery. All except four cases were reduced closely and fixed with TENS (Manufacturer-OrthoMaxTM) under image intensifier retrogradely without injuring the distal femoral epiphysis. In four cases, fracture site was opened for reduction because of soft tissue interposition (Open technique) and in rest 21, reduction was achieved with traction table without opening the fracture site (Close technique) using small F Tool (Synthes<sup>™</sup>). In each follow-up visit, we assessed range of movements, limb length discrepancy, pain around knee, hardware prominence and radiological examination for assessing union.

The knee mobilisation was started in immediate postoperative period as per the patient comfort.

Average time for full weight bearing was after the fracture union which was evident in radiology with a mean of 7.9 weeks (range 6-12 weeks)

Restriction of knee movement was noted in three cases. Rest 22 cases achieved full range of motion in knee within 4-6 weeks.

Patients were followed-up at six weeks, three months, six months and one year [Table/Fig-1]. Non weight-bearing was advised for first six weeks and gradually weight-bearing allowed with confirmation of Grade 3 callus formation on radiology as per Anthony et al., scale [9] for grading of callus formation [Table/Fig-2,3]. Functional assessment was done according to TENS criteria by Flynn JM et al., [Table/Fig-4] [12] implant removal was done in all cases between 4-6 months of surgery.

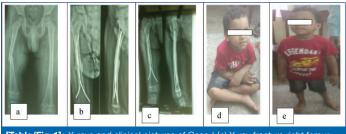

**[Table/Fig-1]:** X-rays and clinical pictures of Case-I {a) X-ray fracture right femur (AP); b) Immediate post-op; c) six months post-op; d) Cross leg sitting at six months; e) Full weight bearing}.

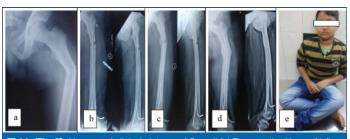

**[Table/Fig-2]:** X-rays and clinical pictures of Case-II {a) Preoperative X-ray of left femur proximal third fracture; b) Immediate postop; c) X-ray at six weeks showing Anthony Grade 2 callus; d) X-ray at six months; e) Clinical picture at six months}.

Grade	X-ray finding				
Grade 0 No identifiable fracture healing					
Grade 1 Primary bone healing with little or no new bone formation					
Grade 2 Periosteal new bone formation on two sides of femur					
Grade 3 Periosteal new bone formation on three or four sides of femur					
[Table/Fig-3]: Anthony et al., scale for grading of callus formation [9].					

Complication Absent Mild extended period for resolval	Variables	Excellent	Successful	Poor
Pain         Absent         Absent         Present           Complication         Absent         Mild         extended period for resolval	0	<1 cm	<2 cm	>2 cm
Complication         Absent         Mild         Major complication and/o	Sequence disorder	5 degree	10 degree	>10 degree
Complication Absent Mild extended period for resolval	Pain	Absent	Absent	Present
morbidity.	Complication	Absent	Mild	Major complication and/or extended period for resolvable morbidity.

RESULTS

A total of 25 patients; 18 (72%) males and 7 (28%) females were available for follow-up. Mean age varied from 5-15 years with peak at 5-9 years (68%). Right side was involved in 18 (72%) patients and left in 7 (28%). The mode of injury was due to Road traffic accidents 15 (60%), fall 8 (32%) and sports 2 (8%). Six (24%) patients were associated with polytrauma like head injury, chest injury or other bone fracture. In 16 (64%), fracture involved the middle third, upper third in 6 (24%) and lower third in 3 (12%) patients. Eleven patients (44%) had transverse, 7 (28%) oblique and 4 (16%) had spiral fracture and 3 (12%) had comminuted fracture. Demographic profile for all patients are discussed below [Table/Fig-5].

Variable	Value (n%)
a) Gender	
Male	18 (72%)
Female	7 (28%)
b) Side involved	
Right	18 (72%)
Left	7 (28%)
c) Type of fracture (configuration)	
Transverse	11 (44%)
Oblique	7 (28%)
Spiral	4 (16%)
Comminuted	3 (12%)
d) Mean age	5-9 yrs
e) Cause of injury	
Road traffic accident	15 (60%)
Fall from height	8 (32%)
Sports	2 (8%)
f)Time interval from trauma to surgery	
0-3 days	8 (32%)
3-5 days	14 (56%)
>5 days	3 (12%)
g) Patients with polytrauma	6 (24%)
h) Location of the Fracture	
Upper third	6 (24%)
Middle third	16 (64%)
Lower Third	3 (12%)
[Table/Fig-5]: Patients demographic profiles.	· ·

Twenty-one (85%) fractures were reduced closely and limited open reduction was required in 4 (16%) cases due to soft tissue interposition. The nail diameter was 40% of the narrowest diameter of the medullary canal which was measured by radiographic ruler [15]. It was measured in the anteroposterior view of the contralateral normal femur.

Nail diameter used were 3.5 mm in 10 patients (40%), 3 mm in 9 (36%), 2.5 mm in 5 (20%) and 4 mm in 1 (4%). Average period of union radiologically was 7.9 weeks (6-12 weeks) by using Anthony et al., scale for grading of callus formation [9]. Functional assessment was done as per TEN scoring criteria described by Flynn JM et al. It was excellent in 19 cases (76%), satisfactory in 4 (16%) and poor in 2 cases (8%) [Table/Fig-6]. Complications were hardware prominence and bursitis in 5 cases (20%), [Table/Fig-7] pain around knee 6 cases (24%), restricted knee motion 3 cases (12%), limb length discrepancy 6 cases (24%). There were no non-union or implant breakage [Table/Fig-8].

Follow-up of all the cases were done in six weeks, three months, six months and one year with maximum follow-up for 24 months.

### DISCUSSION

The most common cause of injury in our study group was Road Traffic Accident (RTA) 15 (60%) cases followed by fall from height

SI no	Limb length discrepancy	Malalign- ment	Pain	Complication	Results
1	-	<5	-		ER
2	-	<5	-		ER
3	-	<5	-		ER
4	9 mm L	5-10	Р	Bursitis +Stiffness	SR
5	-	<5	-		ER
6	-	<5	Р	Bursitis	SR
7	-	<5	-		ER
8	10 mm L	5-10	Р		SR
9	-	<5	-		ER
10	-	<5	-		ER
11	13 mm L	10-15	Ρ	Bursitis + Ulceration +Stiffness	PR
12	5 mm S	<5	-		ER
13	-	<5	-		ER
14	-	<5	-		ER
15	-	<5	-		ER
16	12 mm L	5-10	Ρ	Bursitis+ Ulceration +Stiffness	PR
17	-	<5	-		ER
18	-	<5	-		ER
19	-	<5	-		ER
20	-	<5	-		ER
21	-	<5	-		ER
22	7 mm S	<5	Ρ	Bursitis	SR
23	-	<5	-		ER
24	-	<5	-		ER
25	-	<5	-		ER

[Table/Fig-6]: Functional assessment by TEN scoring criteria by Flynn JM et al., [12 L: Long: S: Short; ER: Excelent result; SR: Statisfactory result; PR: Poor result; P: Present

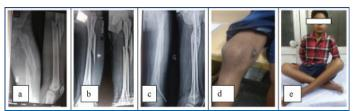

**[Table/Fig-7]:** X-rays and clinical pictures of Case-III {a) X-ray fracture left femur; b) Immediate postop; c) six months postop; d) Complication showing nail tip protrusion; e) Restricted knee flexion on cross leg sitting.

Complications	No. of cases	Percentage			
Pain in knee	6	24%			
Infection					
Superficial	2	8%			
Deep	0				
Delayed union and non union	0				
Limb length discrepancy	6	24%			
Lengthening	4	16%			
Shortening	2	8%			
Malalignment					
a. Varus Angulation	2	8%			
b. Valgus Angulation	2	8%			
c. Anterior	0				
d. Posterior	0				
e. Rotational	0				
Bursa at the tip of nail	5	20%			
ROM of knee restricted	3	12%			
[Table/Fig-8]: Complications of TENS.					

8 (32%). Loder RT et al., reported 88% cases of RTA in their series [16]. Whereas Houshian S et al., reported 48% fall from height and 33% RTA in their series [17].

We had encountered polytrauma injuries other than femur fracture in 6 (24%) cases. Lee ZL et al., had associated injuries in 12 out of 18 children i.e., 66.6% [5]. Houshian S also reported 10% cases of associated head and chest injury [17].

In our series, 16 (64%) fractures were in the middle third, 6 (24%) in upper third and 3 (12%) in distal third. Loder RT et al., reported all cases in middle third [16]. Saikia KC similarly reported 15 cases (68.1%) in the middle one third of femur [18].

Transverse pattern is the most common pattern, 11 (44%) were found in the present study. This has been supported by Rockwood and Wilkin's who stated that simple transverse, closed, non comminuted injury is the most common (>50%) femoral fracture in children [19]. Lee YHD et al., reported 35 (56%) transverse, 15 (24%) oblique, and 13 (21%) spiral fractures in his series of 63 patients [20].

Radiological and clinical union was observed with an average of 7.9 weeks (6-12 weeks) in our series. A 56% cases achieved union within 6-8 weeks. Houshian S et al., reported median union time of 7 (5-9) weeks [17]. Saikia KC et al., similarly achieved union in an average 8.7 weeks (range 6-12 weeks) [18].

Hardware prominence around knee and nail site irritation were seen in 5 (20%), all responded to analgesic and subsided with implant removal. Saikia KC et al., had four cases of nail site irritation leading to two superficial infections which needed oral antibiotics [18]. Restricted range of motion of knee was noted in 3 (12%) cases at six months, this was due to protrusion of nail tip in the distal femur and all regained full range after nail removal. Slongo TF reported the similar cause for knee stiffness due to excessive length of nail [8].

Limb length discrepancy noticed in 6 (24%) cases, four cases of lengthening average 11 mm and two had shortening average 6 mm. This limb length discrepancy was not described as a complaint by the patient and none of them required additional surgery. Houshian S et al., found a leg-length discrepancy of up to 1 cm in six children [17].

In our series, angular malalignment occurred in 4 (16%) cases which were >5 degree. Heybeli M et al., had angulation less than 10 degrees toward varus/valgus or antero/posterior only in four femurs (11.4%) [21]. Flynn JM et al., reported angular malalignment of >5 degree in six cases and >15 degree in two out of 58 cases [12].

Functional assessment was done by using TEN scoring criteria by Flynn JM et al., [12] In our series, excellent results were obtained in 19 (76%), satisfactory 4 (16%) and poor in 2 (8%) patients. Saikia KC et al., had excellent results in 13 (59%), satisfactory 6 (27.2%) and poor in 3 (13.6%) cases [18]. Santosha and Gulrez S had excellent results in 20, satisfactory in nine and poor in one case [11]. Bahinipati J and Mohapatra RA, had excellent result in 76% and poor in eight [15].

Most common disadvantage of this technique is the hardware prominence at the entry site which causes irritation and restriction of knee movement that usually subsides with implant removal. Limb length discrepancy noted in some is never been an issue because of rapid remodeling potential of this age [11]. This method has huge advantages to child and family, by short hospitalisations, free movement without cast, better hygiene and shorter school absence.

It is superior to other techniques as it is minimally invasive, gives sufficient axial stability, and allows early mobilisation and more rapid return to function. Santosha and Gulrez S treated 30 cases with TENS and followed up the patients for two years. They got excellent results in 20 (66.7%) cases, satisfactory in 9 (30%) and poor results in 1 (3.3%) as per Flynn's criteria. Average union time was 11.5 weeks. Most common complication was the soft tissue discomfort near the knee produced by the nail ends. They observed shortening in one case. They concluded TENS to be an ideal implant for paediatric femoral fracture with proper operative technique and after care [11].

Kumar BB and Mohan SS, did a short term study of 40 patients. All were radiologically united at 8-10 weeks period (mean 9 weeks). They reported

excellent results in 33 (82.5%), satisfactory in 7 (17.5%) and noticed complications like limb lengthening in six cases, varus malalignment in four cases, rotational malalignment in three cases. They concluded TENS to be an easy, safe and effective method of management of paediatric femur fracture in a minimally invasive way [13].

Kawalkar A and Badole CM, in their study of 11 patients, noted 100% fracture union between 8-12 weeks, complications like

knee stiffness in three cases, shortening of more than 2 cm in one case and superficial infection in one case. They concluded TENS to be a simple, rapid and effective treatment for paediatric femur fracture between 5-15 years age group [14].

The results of the present study are comparable with other series of management for paediatric femoral shaft fracture discussed below [Table/Fig-9] [11,13-15,17,18,21].

Study	No. of cases	Union time in weeks	Limb length discrepancy	Flynn score (excellent)	Satisfactory	Poor	Nail tip bursitis
Santosha and Gulrez S [11]	30	11.5	1 (<1 cm)	20 (66.7%)	9	1	
Kumar BB et al., [13]	40	9	6	33 (82.5%)	7	-	7 (17.5%)
Kawalkar A et al., [14]         11         9         1 (>2 cm)         6 (54.5%)         4         1							3 (27%)
Bahinipati J et al., [15]	25	8.2	6	76%	16%	8%	20%
Houshian S et al., [17]	31	7	6 (1 cm)	-	-	-	1
Saikia KC et al., [18]         22         8.7         3 (<1.5 cm)         13 (59%)         6         3						4 (18%)	
Heybeli M et al., [21]	35	7.4	7 (<2 cm)	25 (71.4%)	9 (25.7%)	1 (2.9%)	
Present study	25	7.9	6 (<1 cm)	19 (76%)	4 (16%)	2 (8%)	5 (20%)
[Table/Fig.9] · Sturlies showing results of TENS in femoral shaft fractures [11 13-15 17 18 21]							

Limitation(s)

The cons of this study are small sample size to say it as the treatment modality of choice. Also, TENS may not be a good choice of implant for the fracture near the ends of the femur. As it is not a comparative study with other surgical alternative like plate or external fixation, we cannot say it as a superior modality than others.

### CONCLUSION(S)

Titanium elastic nailing system is an effective and minimally invasive method of treatment for femur fracture in children. The biomechanical principle of using two symmetrical titanium elastic nails, supporting inner bone at three points produce bending, axial, translational and rotational stability, allows certain amount of micro-motion at the fracture site thus ensuring optimal development of external callus.

### Acknowledgement

We are thankful to our patients who had participated in our study, OT staff, anesthetists, data keeper, colleagues, friends for their support.

## REFERENCES

- Anderson RL. Conservative treatment of fractures of the femur. Journal of Bone and Joint Surgery. 1967;49:1371-75.
- [2] Dameron TB, Thompson HA. Femoral-shaft fractures in children: treatment by closed reduction and double spica cast immobilisation. J Bone Joint Surg Am. 1959;41:1201-12.
- [3] Irani RN, Nicholson JT, Chung SMK. Long-term results in the treatment of femoral-shaft fractures in young children by immediate spica immobilisation. J Bone Joint Surg [Am]. 1976;58-A:945-51.
- [4] Ligier JN, Metaizeau JP, Prevot J, Lascombes P. Elastic stable intramedullary nailing of femoral shaft fractures in children. J Bone Joint Surg [Br]. 1988;70-B:74-77.
- [5] Lee ZL, Chang CH, Yang WE, Hung SS. Rush pin fixation versus traction and casting for femoral fracture in children older than seven years. Chang Gung Med J. 2005;28:9-15.

- [6] Splain, SH, Denno JJ. Immediate double hip spica immobilisation as the treatment for femoral shaft fractures in children. J Trauma 1985;25:994-96.
  [7] Bar-On E, Sagiv S, Porat S. External fixation or flexible intramedullary nailing for femoral shaft fractures in children. A prospective, randomized study. J Bone Joint
- Surg Br. 1997;79(6):975-78. [8] Slongo TF. Complication and failures of the ESIN technique. Injury. 2005;36:S-
- A78-S-A85. [9] Gonzalez-Herranz P. Burgos-Flores J. Rapariz JM. Lopez-Mondeiar JA. Ocete
- JG, Amaya S. Intramedullary nailing of the femur in children. J Bone Joint Surg Br. 1995;77:262-66.
- [10] Keeler KA, Dart B, Luhmann SJ, Perry L Schoenecker, Madeleine R Ortman, Matthew B Dobbs, et al. Antegrade intramedullary nailing of pediatric femoral fractures using an interlocking pediatric femoral nail and a lateral trochanteric entry point. J Pediatr Orthop. 2009;29(4):345-51.
- [11] Santosha, Gulrez S. Titanium elastic nailing for paediatric femoral shaft fractures: a prospective descriptive study. Int J Res Orthop. 2017;3:501-07.
- [12] Flynn JM, Hresko T, Reynolds RA, Blasier RD, Davidson R, Kasser J. Titanium elastic nails for pediatric femur fractures: a multicenter study of early results with analysis of complications. J Pediatric Orthop. 2001;21:4-8.
- [13] Kumar BB, Mohan SS. Titanium elastic nailing in pediatric femoral diaphyseal fractures in the age group of 5-16years-A short term study. Journal of Clinical Orthopedics and Trauma. 2014;5:203-10.
- [14] Kawaikar A, Badole CM. Percutaneous titanium elastic nail for femoral shaft fracture in patient between 5 and 15 years. Journal of Orthopedics. 2018;15:695-700.
- [15] Bahinipati J, Mohapatra RA. Observational study on titanium elastic nailing in femoral shaft fractures in children. International Journal of Research in Orthopaedics. 2019;5(1):32.
- [16] Loder RT, O'Donnell PW, Feinberg JR. Epidemiology and mechanisms of femur fractures in children. J Pediatr Orthop. 2006;26(5):561-66.
- [17] Houshian S, Buch GC, Pedersen NW, Harving S. Femoral shaft fractures in children-Elastic stable intramedullary nailing in 31 cases. Acta Orthop Scand. 2004;75 (3):249-51.
- [18] Saikia KC, Bhuyan SK, Bhattacharya TD, Saikia SP. Titanium elastic nailing in femoral diaphyseal fractures of children in 6-16 years of age. Indian Journal of Orthopaedics. 2007;41:(4) 381-85.
- [19] Flynn John M, Shaggs David L. Fernoral Shaft Fractures. In:Flynn John M, Shaggs David L, Waters Peter M, editors. Rockwood and Wilkins' Fractures in Children. Philadephia:Wolters Kluwer Health;2015. p.989.
- [20] Lee YHD, Lim KBL, Gao GX, Mahadev A, Lam KS, Tan SB, et al. Traction and spica casting for closed femoral shaft fractures in children. Journal of Orthopedic Surgery. 2007;15(1):37-40.
- [21] Heybeli M, Muratli HH, Celebi L, Gulcek S, Bicimoglu A. The results of intramedullary fixation with titanium elastic nails in children with femoral fractures. Acta Orthop Traumatol Turc. 2004;38(3):178-87.

#### PARTICULARS OF CONTRIBUTORS:

- 1. Associate Professor, Department of Orthopaedics, SCB Medical College, Cuttack, Odisha, India.
- 2. Assistant Professor, Department of Orthopaedics, SCB Medical College, Cuttack, Odisha, India.
- 3. Assistant Professor, Department of Orthopaedics, SCB Medical College, Cuttack, Odisha, India.
- 4. Senior Resident, Department of Orthopaedics, SCB Medical College, Cuttack, Odisha, India.
- 5. Junior Resident, Department of Orthopaedics, SCB Medical College, Cuttack, Odisha, India.
- 6. Junior Resident, Department of Orthopaedics, SCB Medical College, Cuttack, Odisha, India.

#### NAME, ADDRESS, E-MAIL ID OF THE CORRESPONDING AUTHOR:

Ramesh Chandra Maharaj,

SCB Medical College, Cuttack, Odisha, India.

E-mail: rameshchandramaharaj@gmail.com

### AUTHOR DECLARATION:

- Financial or Other Competing Interests: None
- Was Ethics Committee Approval obtained for this study? Yes
- Was informed consent obtained from the subjects involved in the study? Yes
- For any images presented appropriate consent has been obtained from the subjects. Yes

- Plagiarism X-checker: Apr 23, 2020
- Manual Googling: Jul 10, 2020
   iThentiecte Setture 0, 10, 2020
- iThenticate Software: Sep 19, 2020 (13%)

Date of Submission: Apr 22, 2020 Date of Peer Review: Jun 04, 2020 Date of Acceptance: Jul 10, 2020 Date of Publishing: Oct 01, 2020

ETYMOLOGY: Author Origin